

1/13

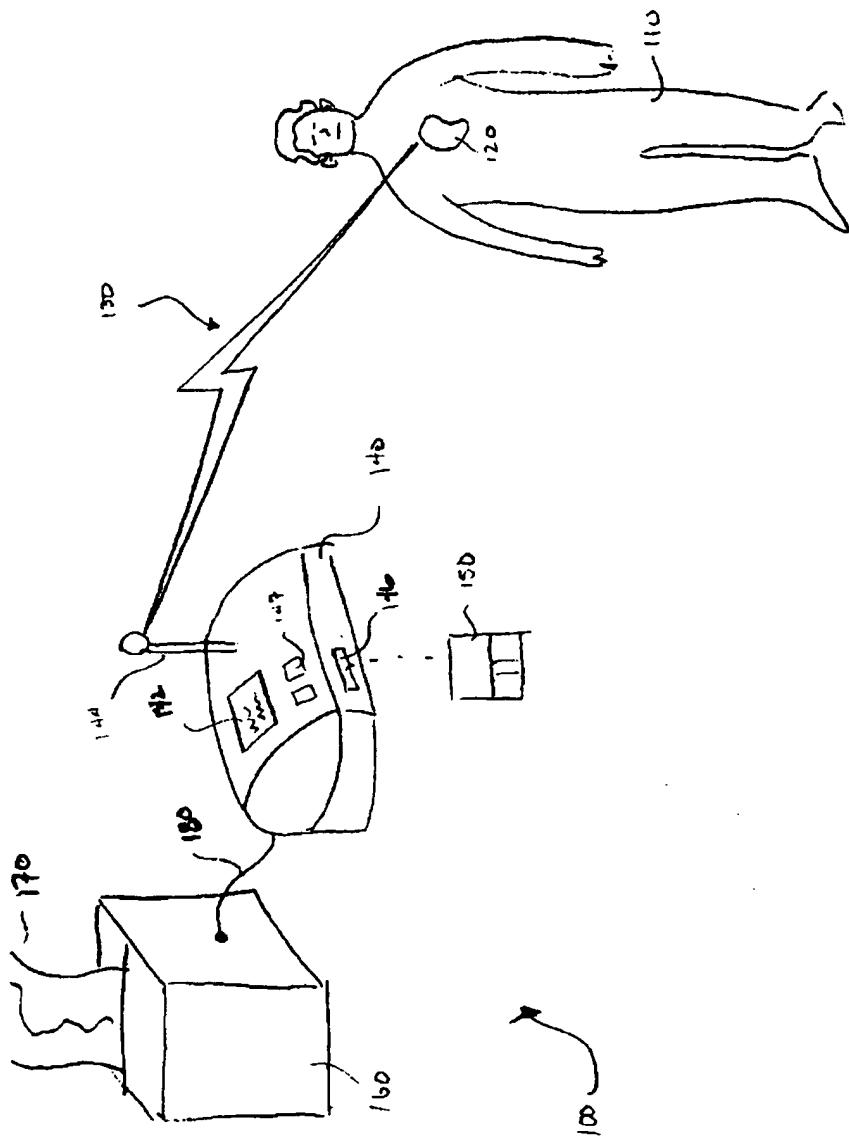

Fig. 1 (Piora Aer)

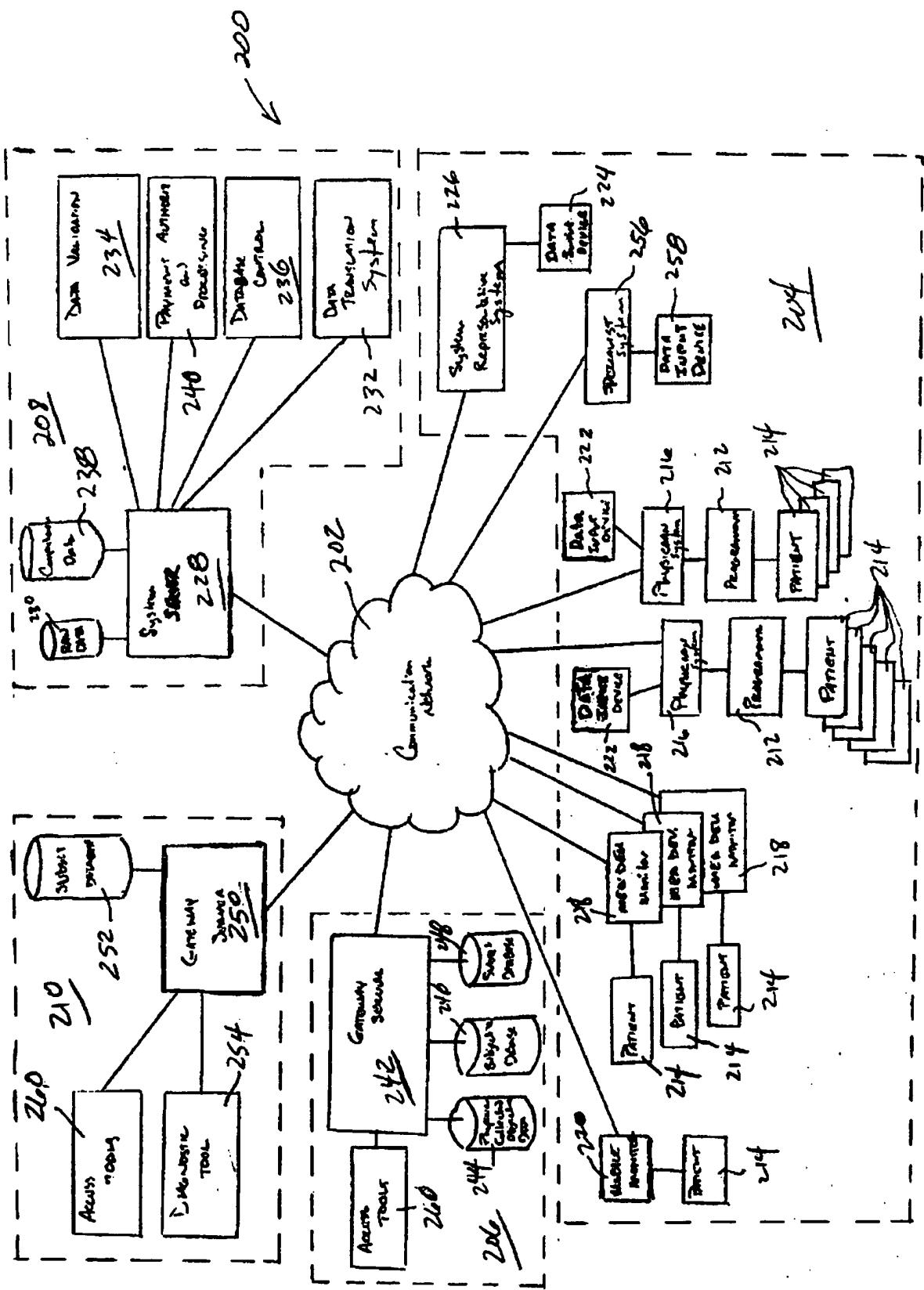

Fig. 2

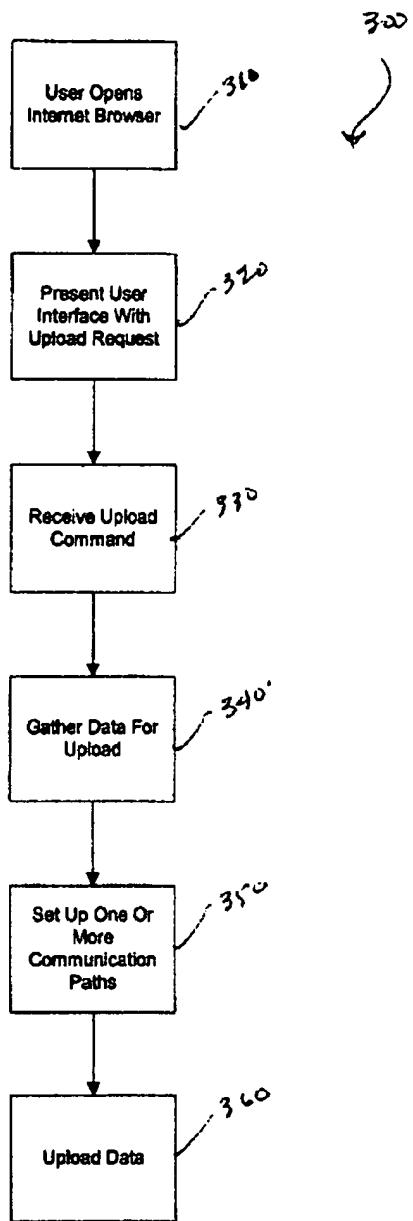

Fig. 3

4/13

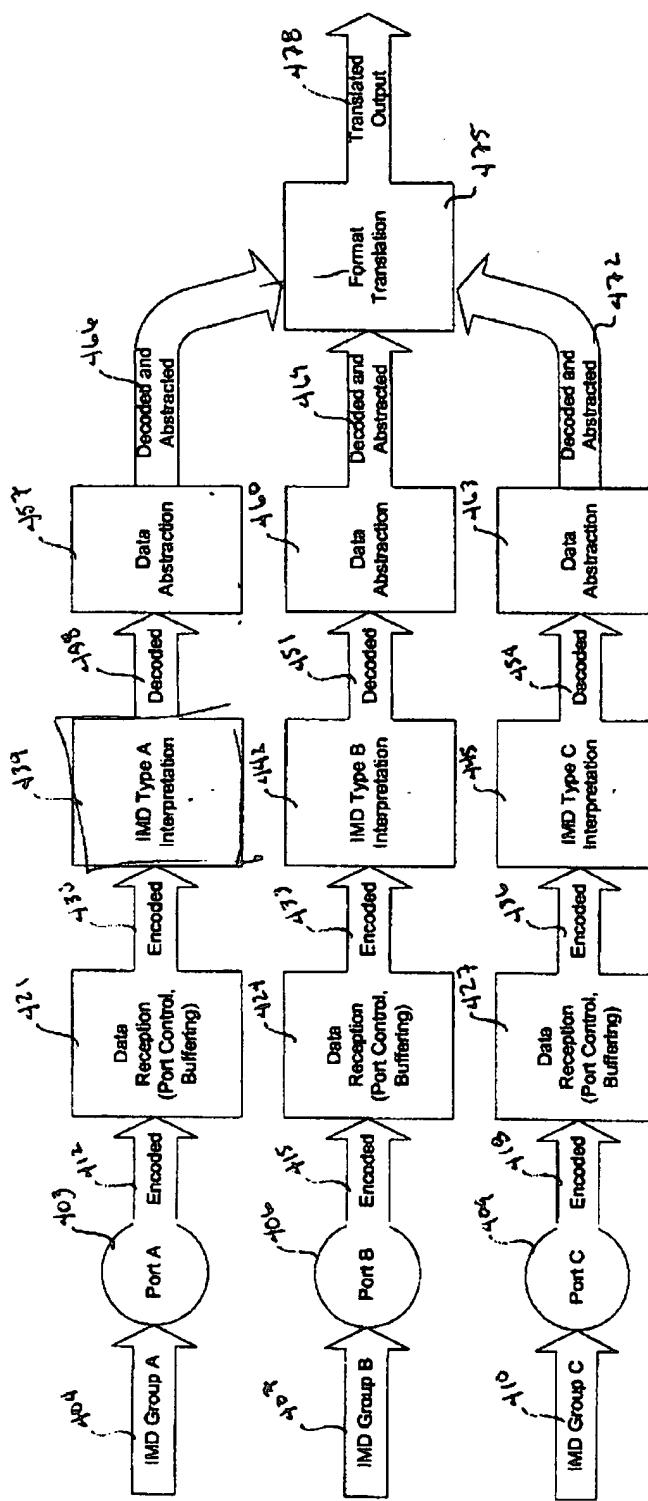

Fig. 4

5/13

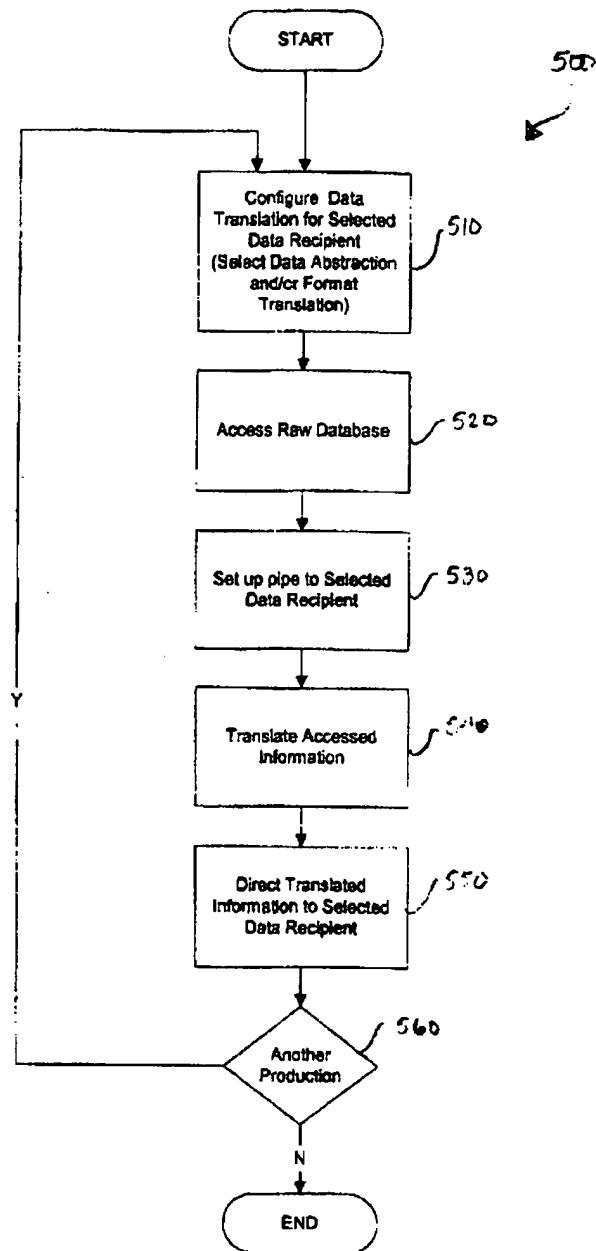

FIG. 5

6/13

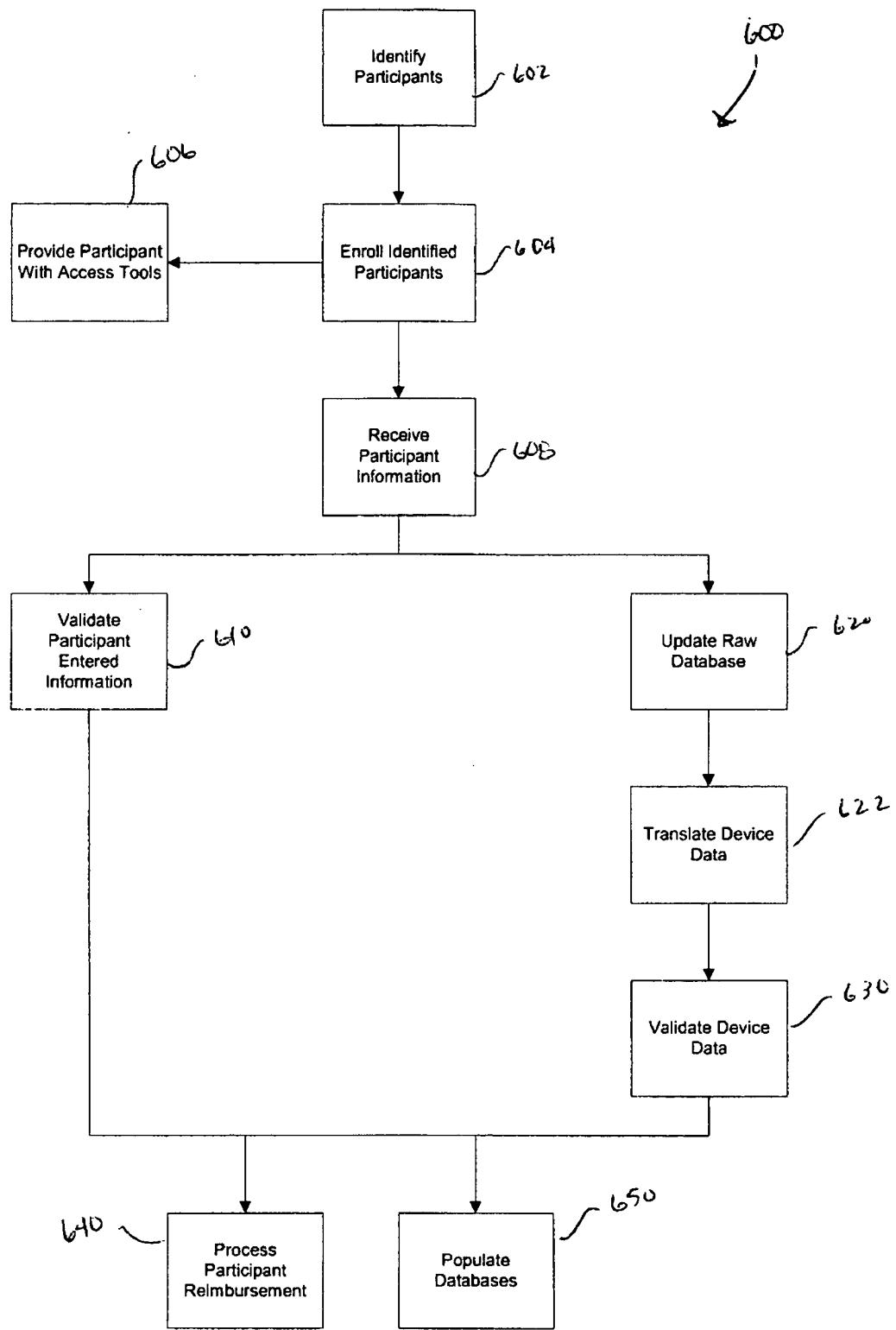

Fig. 6a

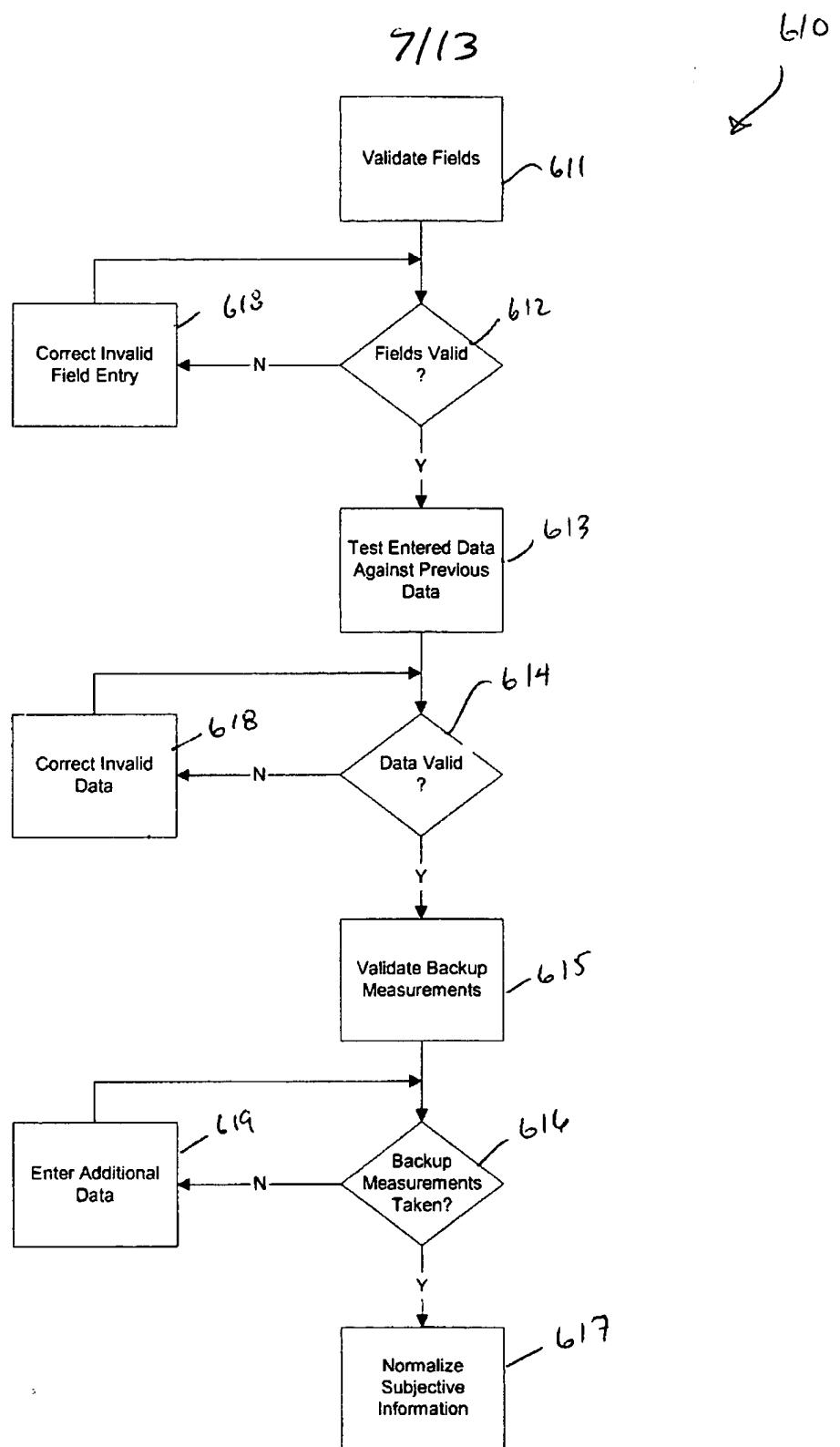

Fig. 6b

8/13

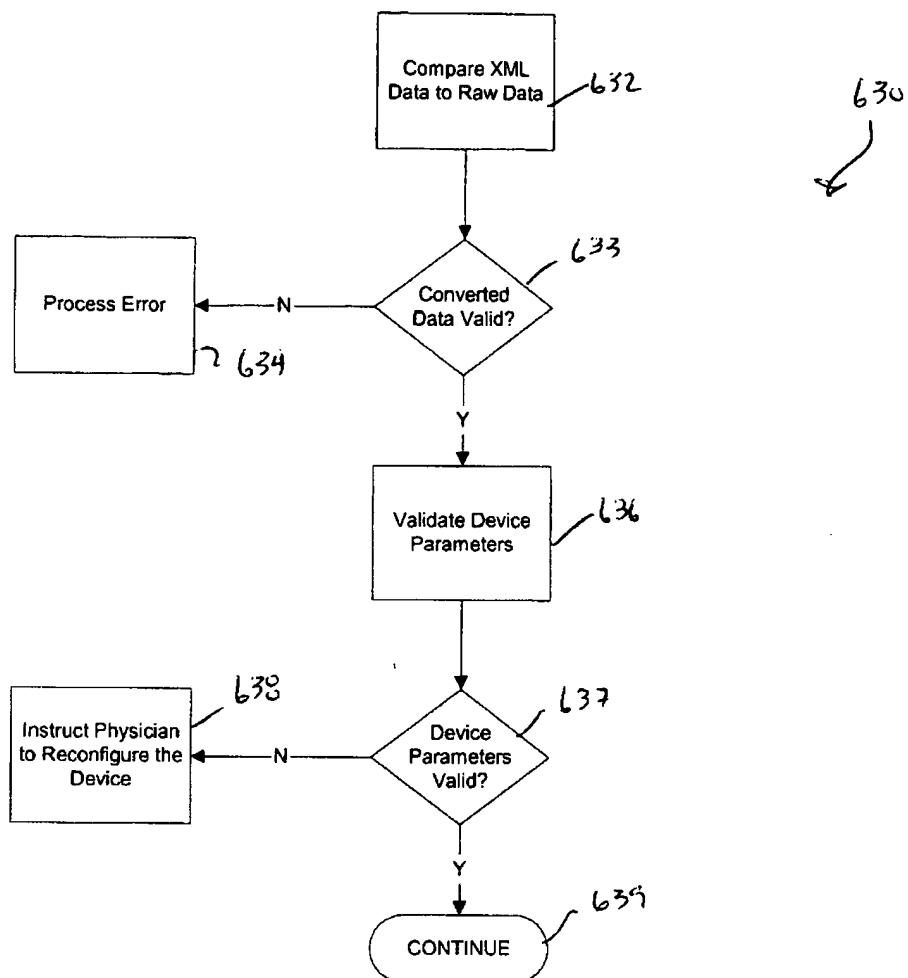

Fig. 6c

9/13

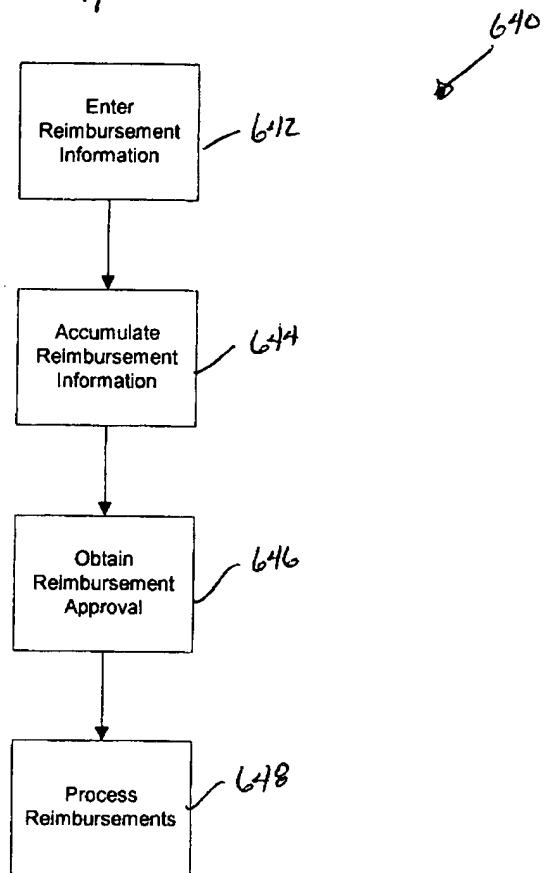

Fig. 6d

10/13

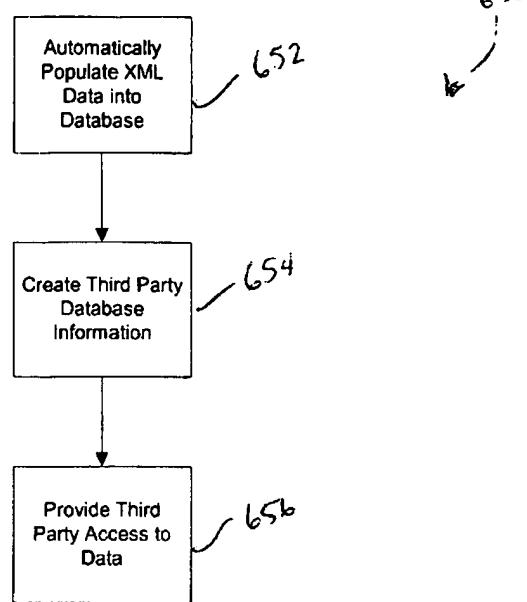

Fig. 6e

11/13

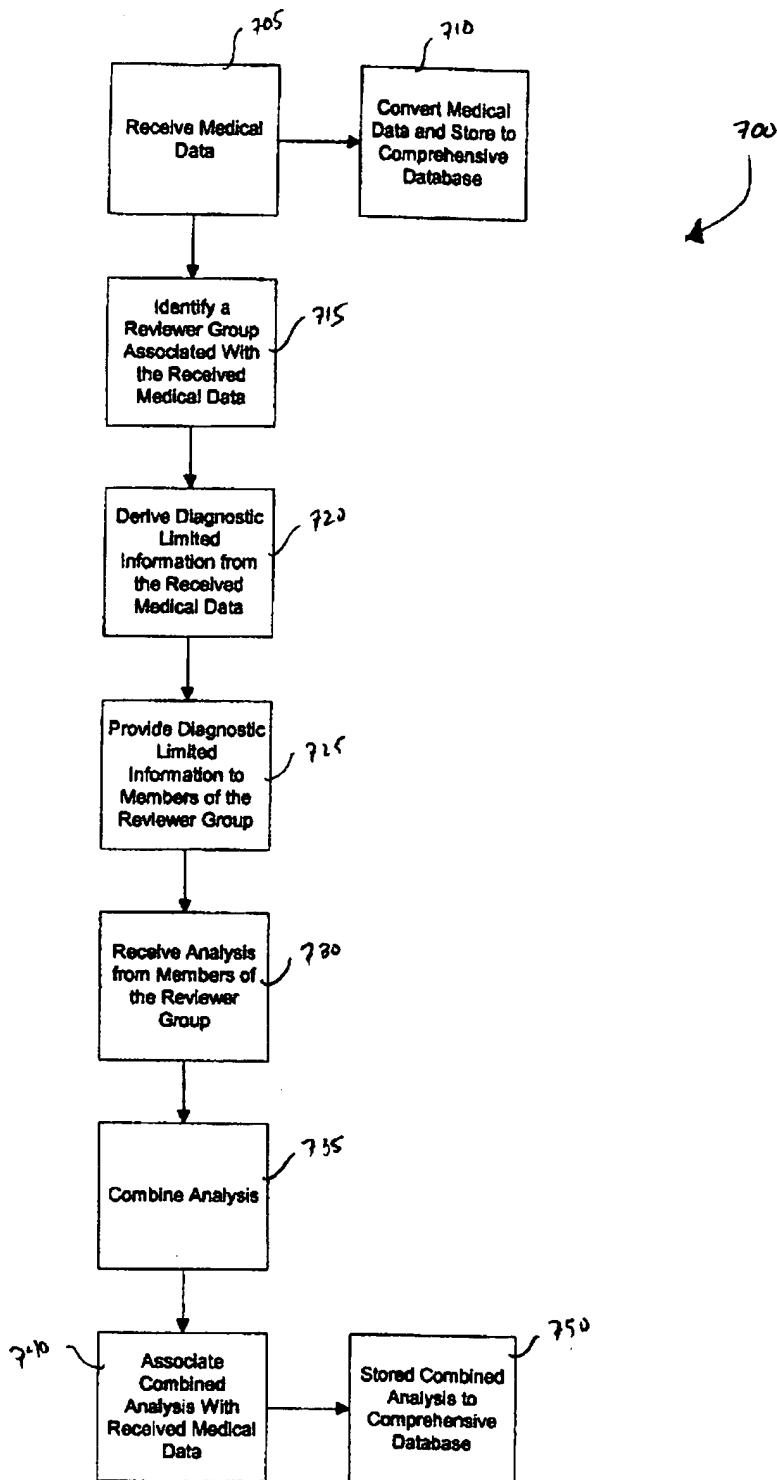

Fig. 7

12/13



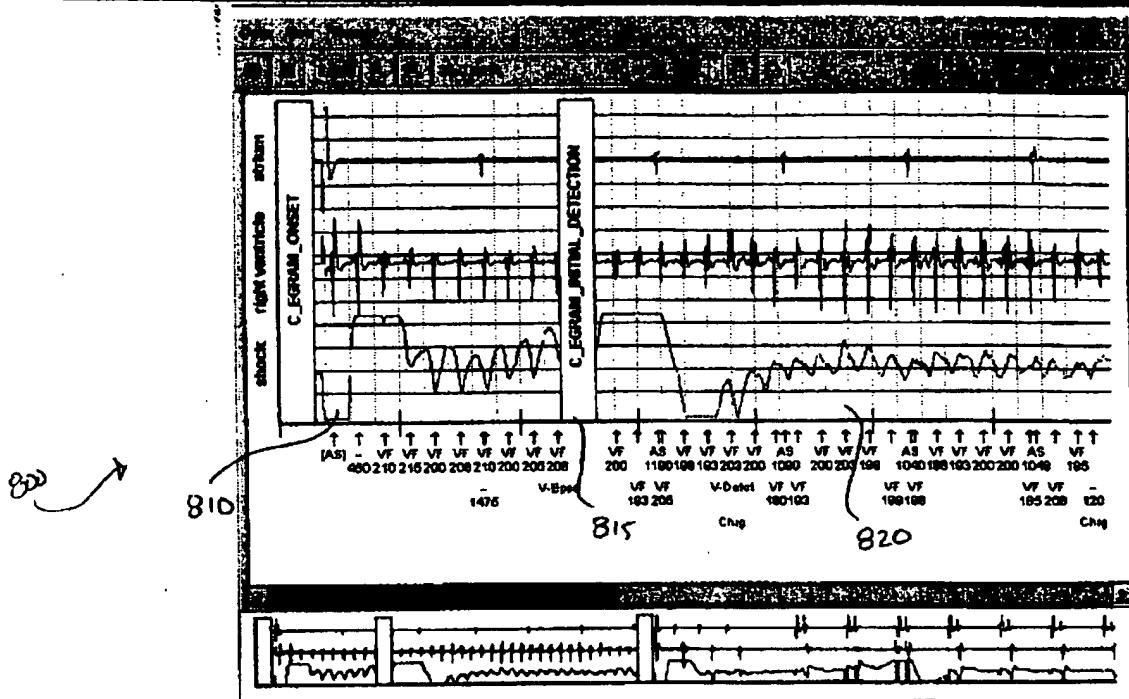

Please classify this EGM as one of the following arrhythmic types:

825

Notes:

534

33

Fig. 8

BEST AVAILABLE COPY

13/13

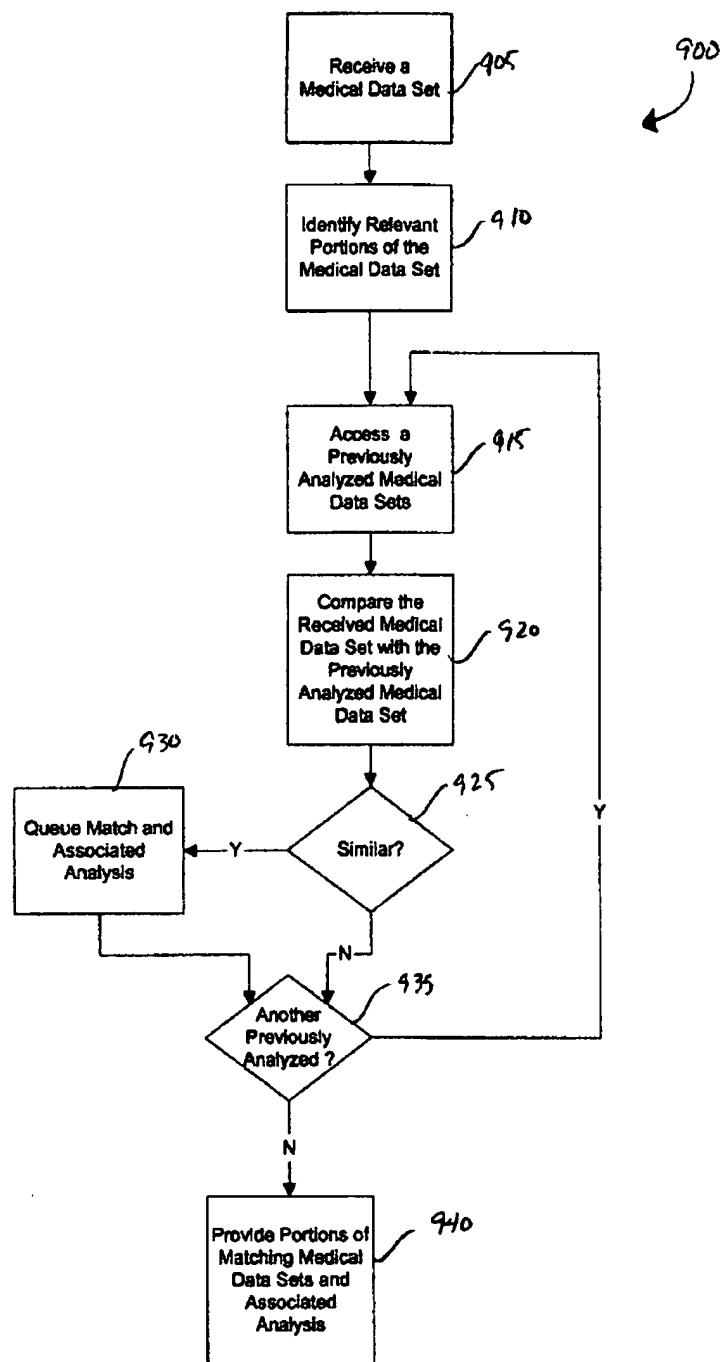

Fig. 9